Robib and Telemedicine









September 2002 Telemedicine Clinic in Robib

Report and photos submitted by David Robertson

On Tuesday, September 24, 2002, Sihanouk Hospital Center of Hope nurse Koy Somontha gave the monthly Telemedicine examinations at the Robib Health Clinic. David Robertson transcribed examination data and took digital photos, then transmitted and received replies from several Telepartners physicians in Boston and from Dr. Gary Jacques, of the Sihanouk Hospital Center of Hope (SHCH) in Phnom Penh. Data was transmitted via the Hironaka School Internet link.

The following day, all patients returned to the Robib Health Clinic, Nurse "Montha" discussed advice received from the physicians in Boston and Phnom Penh with the patients.

Following are the e-mail, digital photos and medical advice replies exchanged between the Telemedicine team in Robib, Telepartners in Boston, and the Sihanouk Hospital Center of Hope in Phnom Penh:

Date: Mon, 23 Sep 2002 03:09:29 -0700 (PDT)

From: David Robertson davidrobertson1@yahoo.com

Subject: Reminder, Cambodia Telemedicine, 24 September 2002

To: JKVEDAR@PARTNERS.ORG, KKELLEHER@PARTNERS.ORG,

"Gere, Katherine F." < KGERE@PARTNERS.ORG >, ggumley@bigpond.com.kh,

Karen Jacques < jacques@bigpond.com.kh>

Cc: dmr@media.mit.edu, "Kedar, Iris,M.D." <IKEDAR@PARTNERS.ORG>,

Jennifer Hines <sihosp@bigpond.com.kh>, aafc@forum.org.kh,

Bernie Krisher <bernie@media.mit.edu>, telemedicine cambodia@yahoo.com

Please reply to dmr@media.mit.edu Hello from Robib, Cambodia.

A quick reminder that the next Telemedicine Clinic in Robib, Cambodia is this Tuesday, 24 September 2002. I'll send out the cases in a few batches on Tuesday (hopefully late morning, late afternoon, and in the evening, Cambodia time.)

We have the follow-up clinic with the patients on Wednesday morning (8:00am, 25 September 2002, Robib time.) Best if we could receive your e-mail advice before this time (Tuesday, 9:00pm, 24 September 2002, in Boston.)

Thanks again for your help.

Best regards,

David

Date: Mon, 23 Sep 2002 21:12:04 -0700 (PDT)

From: David Robertson davidrobertson1@yahoo.com

Subject: Cambodia Telemedicine, 24 Sept. 2002, Patient # 1, NGET SOEUN, male, 59 years

old

To: JKVEDAR@PARTNERS.ORG, KKELLEHER@PARTNERS.ORG,

"Gere, Katherine F." < KGERE@PARTNERS.ORG>, ggumley@bigpond.com.kh,

gjacques@ucd.net, jacques@bigpond.com.kh

Cc: "Kedar, Iris,M.D." <IKEDAR@PARTNERS.ORG>, Jennifer Hines <sihosp@bigpond.com.kh>, aafc@forum.org.kh, Bernie Krisher <bernie@media.mit.edu>, dmr@media.mit.edu, telemedicine_cambodia@yahoo.com
Please reply to dmr@media.mit.edu
Telemedicine Clinic in Robib, Cambodia - 24 September 2002

Patient #1: NGET SOEUN, male, 59 years old, farmer



Chief complaint: Upper abdominal pain and burping for one and a half months. Left scrotum has been swollen for two months.

History of present illness: Two months ago he got upper abdominal pain and burping. It developed day to day, especially gets more pain after a meal. Sometimes he felt better after visiting a pharmacy and buying antacid. He gets these symptoms accompanied by abdominal distension and nausea. In addition to above symptoms, he has a problem with the left scrotum. It gets more painful and increases in size when he walks or is working, normal size when he sleeps.

Current medicine: None.

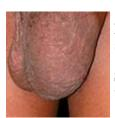

Past medical history: In 1984, he got malaria, but completed treatment suggested by medical doctor.

Social history: Drank alcohol for more than 20 years, smoked for more than 40 years, but quit both about three months ago.

Family history: Unremarkable

Allergies: Vitamin B12.

Review of system: Has no fever, no cough, no diarrhea, no chest pain, and no headache, has burping, has nausea, and no weight loss.

Physical exam

General Appearance: Looks okay

BP: 140/80 **Pulse**: 80 **Resp**.: 20 **Temp**. : 36.5

Hair, eyes, ears, nose, and throat: Okay.

Neck: No goiter, no lymph node.

Lungs: Crackle on left side from upper to lower. Right side clear.

Heart: Regular rhythm, no murmur

Abdomen: Soft, mild distension, no HSM, positive bowel sound, and no

mass.

Limbs: Okay.

Genitals: Left scrotum increased size and soft, not hot.

Assessment: Dyspepsia, Pulmonary TB? Left hernia.

Recommend: Should we refer him to Kampong Thom for chest x-ray, CBC, abdominal ultrasound, and consultation with surgeon about hernia?

From: "Gary Jacques" <gjacques@ucd.net>
To: "David Robinson" <dmr@media.mit.edu>

Subject: RE patient 1:Nget Soeun

Date: Tue, 24 Sep 2002 14:06:48 +0700

Importance: Normal

Yes, precisely. You may start patient on an antacid if you have one available. The hospita;l might also consider an upper GI series to rule out peptic ulcer disease or tumor. --Gary Jacques

From: "Kedar, Iris, M.D." < IKEDAR@PARTNERS.ORG>

To: 'David Robertson' <davidrobertson1@yahoo.com>

Cc: "Kelleher, Kathleen M. - Telemedicine" <KKELLEHER@PARTNERS.ORG> Subject: RE: Cambodia Telemedicine, 24 Sept. 2002, Patient # 1, NGET SOEUN

, male, 59 years old

Date: Tue, 24 Sep 2002 12:53:09 -0400

Hi,

My recommendations follow.

- 1. Dyspepsia. DDx include GERD and peptic ulcer disease.
- check h. pylori
- famotidine 20 mg po BID
- avoid spicy foods, coffee, chocolate, peppermint, all of which can exacerbate GERD
- 2. Scrotal mass. DDx does include a hernia, suggested by increase in size with exertion. However, this needs further evaluation to rule-out other causes including a malignancy.
- ultrasound
- surgery evaluation
- 3. Abnormal lung exam. CXR reasonable.

Thanks.

Sincerely,

Iris Kedar, M.D.

Date: Mon, 23 Sep 2002 21:13:54 -0700 (PDT)

From: David Robertson <davidrobertson1@yahoo.com>

Subject: Cambodia Telemedicine, 24 Sept. 2002, Patient # 2, PEN VANNA, female, 37 years

old

To: JKVEDAR@PARTNERS.ORG, KKELLEHER@PARTNERS.ORG,

 $"Gere, Katherine F." < \!\! KGERE@PARTNERS.ORG \!\!>\!\! , ggumley@bigpond.com.kh,$

gjacques@ucd.net, jacques@bigpond.com.kh

Cc: "Kedar, Iris,M.D." <IKEDAR@PARTNERS.ORG>,

Jennifer Hines <sihosp@bigpond.com.kh>, aafc@forum.org.kh,

Bernie Krisher <bernie@media.mit.edu>, dmr@media.mit.edu,

telemedicine_cambodia@yahoo.com

Please reply to dmr@media.mit.edu

Telemedicine Clinic in Robib, Cambodia 24 September 2002

Patient #2: PEN VANNA, female, 37 years old, teacher

Chief complaint: She has limb numbness, frequency of urination, and sometimes chest tightness radiating to upper back, on and off for six months.

History of present illness: For six months patient has had chest tightness and frequency of urination, chest pain like burning, sometimes get worse during nighttime, better after a massage on chest. Pain radiates to upper back, lasting 20 minutes per occurrence, and it happens once per day. She



gets these symptoms accompanied by headache, dizziness, blurred vision, and limb numbness and sweating.

Current medicine: Paracetemol, 1 gram per day, for one month.

Past medical history: In 1995, she had Typhoid Fever.

Social history: Unremarkable

Family history: Unremarkable

Allergies: Solucamp, in 1993.

Review of system: Has chest tightness, has dizziness, has headache, no diarrhea, has upper abdominal pain, no fever, no stool with blood, no dyspnea, and no cough.

Physical exam

General Appearance: Looks well. BP: Left = 160/100, Right = 180/120

Pulse: 80 Resp.: 20 Temp. : 36.5

Hair, eyes, ears, nose, and throat: Okay.

Lungs: Clear both sides.

Heart: Regular rhythm, no murmur

Abdomen: Soft, flat, not tender, positive bowel sound, and no mass.

Limbs: Not swollen, not stiff, mild numbness on the soles.

Blood Sugar: 185mg/dl

Urinalysis: Glucose +3, Urobilinogen +2.

Assessment: Mild Hypertension, DM Type II, Ischaemic heart disease?

Recommend: Can we try medication that we have in the village like:

- Propranolol, 20mg daily, for one month
- Diamecrone, 40mg daily, for one month

- Paracetemol, 500mg, four times per day, for one month

Or should we send her to Kampong Thom Hospital to evaluate her and do some blood work like lyte, create, Bun, CBC, and Chest x-ray and EKG?

From: "Gary Jacques" <gjacques@ucd.net>
To: "David Robinson" <dmr@media.mit.edu>

Subject: Patient pen vanna

Date: Tue, 24 Sep 2002 14:15:04 +0700

Importance: Normal

This patient should be sent to a medicine clinic for diagnostic evaluation.

She has possible symptoms of diabetes or cystitis.

she has elevated blood pressure on one exam but needs repeat to confirm.

Unclear cause of chest tightness. Needs MD to evaluate.

Thanks -- Gary

From: "Kedar, Iris,M.D." < IKEDAR@PARTNERS.ORG>
To: 'David Robertson' < davidrobertson1@yahoo.com>

Cc: "Kelleher, Kathleen M. - Telemedicine" <KKELLEHER@PARTNERS.ORG> Subject: RE: Cambodia Telemedicine, 24 Sept. 2002, Patient # 2, PEN VANNA,

female, 37 years old

Date: Tue, 24 Sep 2002 12:37:34 -0400

Hi

This patient has several problems and should be transported to Kampong Thom Hospital. My recommendations follow:

- 1. Diabetes with associated peripheral neuropathy.
- I am not familiar with diamecrone, but if this is a diabetes agent that is fine, she needs some medication to control her blood sugar
- Chem7 to check blood glucose and evaluate renal function
- other basic diabetes care includes eye exam and foot exam
- 2. Hypertension. Her diastolic blood pressure is quite high. I would not treat her with a betablocker as this can mask symptoms of hypoglycemia. A better choice is a an ACE inhibitor, which can slow the progression of renal disease in a diabetic.
- 3. Chest pain. The ddx include musculoskeletal, supported by the improvement with massage; hearburn, supported by the burning nature and the fact that it is worse at night. The radiation to the back brings up an aortic dissection, but this is less likely given the pain is not acute onset or sharp, and she does not have >30mm Hg differential in blood pressure in opposite arms. Ischemic chest pain is possible.
- EKG
- CXR
- Ibuprofen 600mg TID with food for possible musculoskeletal component of pain I hope this helps. Thanks.

Sincerely,

Iris Kedar, M.D.

Date: Tue, 24 Sep 2002 00:42:57 -0700 (PDT)

From: David Robertson <davidrobertson1@yahoo.com>

Subject: Cambodia Telemedicine, 24 Sept. 2002, Patient # 3, CHEUY PO, male, 18 months

old, TEXT

To: JKVEDAR@PARTNERS.ORG, KKELLEHER@PARTNERS.ORG,

"Gere, Katherine F." < KGERE@PARTNERS.ORG>, ggumley@bigpond.com.kh,

gjacques@ucd.net, jacques@bigpond.com.kh

Cc: "Kedar, Iris,M.D." < IKEDAR@PARTNERS.ORG >,

Jennifer Hines <sihosp@bigpond.com.kh>, aafc@forum.org.kh,

Bernie Krisher <bernie@media.mit.edu>, dmr@media.mit.edu,

telemedicine_cambodia@yahoo.com

Please reply to dmr@media.mit.edu

Telemedicine Clinic in Robib, Cambodia 24 September 2002

Patient #3: CHEUY PO, male, 18 months old, child. Mother is SREY TAING KEA

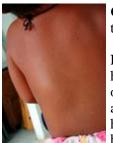

Chief complaint: Left back is swollen and painful after falling down from the house three days ago.

History of present illness: Three days ago, the little boy fell from the house, height about 2.5 meters, and fell on the steps on the left middle side of his back. He has swelling and the mass has increased day to day, accompanied by pain, nausea, fever and dyspnea. His mother did not bring him to the hospital or health center, his first medical care is when she brought the boy to us.

Current medicine: Paracetemol, 600 mg per day, for three days.

Past medical history: Two months ago, he had Dengue Fever.

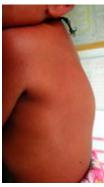

Social history: Unremarkable

Family history: Unremarkable

Allergies: Unremarkable

Review of system: Has cough, no diarrhea, has mild dyspnea, has mild

fever, no bleeding, and no abdominal distension.

Physical exam

General Appearance: Looks mildly sick.

Pulse: 140 Resp.: 34 Temp.: 37.7

Hair, eyes, ears, nose, and throat: Okay. Lungs: Okay, no crackle and no wheezing.

Heart: Regular rhythm, no murmur

Abdomen: Soft, flat, not tender, and positive bowel sound.

Back: Left side has a swelling mass, size about 4 x 4 cm, painful, not hot,

spinal bone is okay but left back has mild deformity.

Limbs: Okay.

Assessment: Left back rib fracture? Left back rib hematoma secondary to

trauma?

Recommend: Should we refer him to a pediatric hospital in Kampong Thom or Phnom Penh for chest x-ray and another evaluation?

From: "Gary Jacques" <gjacques@ucd.net>
To: "David Robinson" <dmr@media.mit.edu>

Subject: Cjeuy po

Date: Tue, 24 Sep 2002 15:08:07 +0700

Importance: Normal

I have no picture of this child or the swelling. Could be a hematoma. Concerned about the h/o of fever. Send him to a pediatric hospital for evaluation. Thanks, Gary

From: "Kedar, Iris,M.D." < IKEDAR@PARTNERS.ORG>

To: 'David Robertson' <davidrobertson1@yahoo.com>

Cc: "Kelleher, Kathleen M. - Telemedicine" < KKELLEHER@PARTNERS.ORG>,

"Kvedar, Joseph Charles, M.D." < JKVEDAR@PARTNERS.ORG>

Subject: RE: Cambodia Telemedicine, 24 Sept. 2002, Patient # 3, CHEUY PO,

male, 18 months old, TEXT

Date: Tue, 24 Sep 2002 17:57:31 -0400

Hi,

This boy needs to be hospitalized for his growing left sided mass and dyspnea. His mass is likely an accumulation of blood given the time course. I worry about a pneumothorax as well given his dyspnea and respiratory rate despite a reported normal lung exam. I recommend the following:

- Chest x-ray to r/o pnuemothorax or hemothorax
- spine and pelvis x-rays to rule-out other fractures given the significant fall
- Abdominal CT is preferable, alternatively abdominal ultrasound to rule-out causes of bleeding to include a renal laceration, splenic laceration, or soft tissue hematoma
- careful monitoring of his blood pressure and respiratory status
- paracematol as you are doing for his pain

I hope this helps.

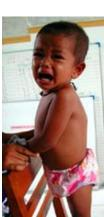

Date: Tue, 24 Sep 2002 00:48:23 -0700 (PDT)

From: David Robertson <davidrobertson1@yahoo.com>

Subject: Cambodia Telemedicine, 24 Sept. 2002, Patient # 4, THAT SAROEUN, female, 42

years old

To: JKVEDAR@PARTNERS.ORG, KKELLEHER@PARTNERS.ORG,

"Gere, Katherine F." < KGERE@PARTNERS.ORG>, ggumley@bigpond.com.kh,

gjacques@ucd.net, jacques@bigpond.com.kh

Cc: "Kedar, Iris,M.D." < IKEDAR@PARTNERS.ORG>,

Jennifer Hines <sihosp@bigpond.com.kh>, aafc@forum.org.kh, Bernie Krisher <bernie@media.mit.edu>, dmr@media.mit.edu,

telemedicine_cambodia@yahoo.com Please reply to dmr@media.mit.edu

Telemedicine Clinic in Robib, Cambodia 24 September 2002

Patient #4: THAT SAROEUN, female, 42 years old, farmer

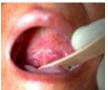

Chief complaint: Sore throat for the last seven days.

History of present illness: Seven days ago patient got sore throat, more painful during drinking or eating. She hasn't taken any medicine at all, no medical treatment except to see us.

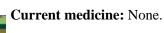

Past medical history: Unremarkable

Social history: Unremarkable

Family history: Unremarkable

Allergies: None

Review of system: Has sore throat, no abdominal pain, has headache, no chest pain, no dyspnea, no stool with blood, and has mild fever.

Physical exam

General Appearance: Looks well.

BP: 100/68 **Pulse:** 80 **Resp.:** 20 **Temp.:** 37.3

Hair, eyes, ears, and nose: Okay.

Throat: Right tonsil has mild hypertrophy and a few white points and pus

on it, mild redness, and tongue has some white plaque.

Lungs: Clear both sides.

Heart: Regular rhythm, no murmur

Abdomen: Soft, flat, not tender, and positive bowel sound.

Limbs: Okay.

Assessment: Pharyngitis.

Recommend: Can we cover her with medication like:

- Amoxycillin, 500mg, three times daily, for ten days.
- Paracetemol, 500mg, four times per day, for seven days.

Please give me any other ideas.

From: "Gary Jacques" <gjacques@ucd.net>
To: "David Robinson" <dmr@media.mit.edu>

Subject: That Saroeun

Date: Tue, 24 Sep 2002 15:18:44 +0700

Importance: Normal

Agree with your assessment of pharyngitis. Treatment with amox 500mg t.i.d. for 10 days is

fine and follow up to make sure symptoms resolve.

Thanks -Gary

From: "Kedar, Iris,M.D." < IKEDAR@PARTNERS.ORG>

To: 'David Robertson' <davidrobertson1@yahoo.com>

Cc: "Kelleher, Kathleen M. - Telemedicine" <KKELLEHER@PARTNERS.ORG> Subject: RE: Cambodia Telemedicine, 24 Sept. 2002, Patient # 4, THAT SAROE

UN, female, 42 years old

Date: Tue, 24 Sep 2002 12:00:03 -0400

Hi.

I agree that bacterial pharyngitis is likely diagnosis given the timing, associated low-grade fever, and erythema/exudate on throat. However, the description of white plaques on the tongue also raises the question of thrush.

I would treat either with amoxicillin for 10 days as you suggest, or with penicillin 500mg three times a day X 10 days. Paracetamol is fine for symptoms. The importance of treatment is to cover strep and prevent complications including rheumatic fever.

If anyone else in the family or close contacts develops a sore throat they should be treated empirically as well with antibiotics.

If her symptoms do not improve I would consider treatment for thrush with a topical azole such as clotrimazole troches or nystatin.

Thanks.

Sincerely,

Iris Kedar, M.D.

Date: Tue, 24 Sep 2002 02:59:51 -0700 (PDT)

From: David Robertson <davidrobertson1@yahoo.com>

Subject: Cambodia Telemedicine, 24 Sept. 2002, Patient # 5, YIM PHON, male, 66 years old

To: JKVEDAR@PARTNERS.ORG, KKELLEHER@PARTNERS.ORG,

"Gere, Katherine F." < KGERE@PARTNERS.ORG>, ggumley@bigpond.com.kh,

gjacques@ucd.net, jacques@bigpond.com.kh

Cc: "Kedar, Iris,M.D." < IKEDAR@PARTNERS.ORG >,

Jennifer Hines <sihosp@bigpond.com.kh>, aafc@forum.org.kh,

Bernie Krisher <bernie@media.mit.edu>, dmr@media.mit.edu,

telemedicine_cambodia@yahoo.com

Please reply to dmr@media.mit.edu

Telemedicine Clinic in Robib, Cambodia 24 September 2002

Patient #5: YIM PHON, male, 66 years old, farmer

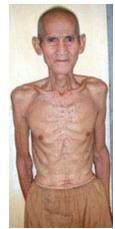

Chief complaint: Has weakness and shortness of breath on and off for last six months.

History of present illness: Six months ago he got shortness of breath and weakness on and off. Shortness of breath increases when he walks or works, better when he rests or sleeps. He got these symptoms over six months accompanied by 3-4 kg weight loss, headache, and blurred vision. His first medical attention for these problems was when he came to see us.

Current medicine: None.

Past medical history: Two years ago he had pulmonary TB. He was admitted to Preah Vihear Provincial Hospital for five months, covered with TB medication for five months, and then discharged.

Social history: Smoking for 40 years, drinking for 25 years, and quit both two years ago.

Family history: Unremarkable

Allergies: Penicillin.

Review of system: No chest pain, no cough, has shortness of breath, has mild fever, no stool with blood, no abdominal pain, and sometimes sweats at night.

Physical exam

General Appearance: Looks skinny.

BP: 140/80 **Pulse:** 84 **Resp.:** 28 **Temp.:** 36.5

Hair, ears, nose and throat: Okay.

Eves: Mild pale.

Lungs: Crackle both sides from top to lower.

Heart: Regular rhythm, no murmur

Abdomen: Soft, flat, not tender, positive bowel sound, and no mass.

Limbs: Okay.

Assessment: Pulmonary TB relapse? Malnutrition.

Recommend: Should we refer him to Kampong Thom Hospital for chest x-ray, CBC, and AFB exam?

From: "Gary Jacques" <gjacques@ucd.net>
To: "David Robinson" <dmr@media.mit.edu>

Subject: yim phon (pt#5)

Date: Wed, 25 Sep 2002 08:53:53 +0700

Importance: Normal

I agree. Send him to the hospital for CXR, Sputum exam, CBC, other work up

as needed. --Gary Jacques

From: "Kvedar, Joseph Charles, M.D." < JKVEDAR@PARTNERS.ORG>

To: 'David Robertson' <davidrobertson1@yahoo.com>

Cc: "Kelleher, Kathleen M. - Telemedicine" <KKELLEHER@PARTNERS.ORG> Subject: RE: Cambodia Telemedicine, 24 Sept. 2002, Patient # 5, YIM PHON,

male, 66 years old

Date: Tue, 24 Sep 2002 21:15:30 -0400

I agree that the first step should be exam at Preah Vihear Provincial Hospital for a Tb work up.

Joseph C. Kvedar, MD Director, Partners Telemedicine Vice Chair, Department of Dermatology Harvard Medical School Two Longfellow Place, Suite 216 Boston, MA 02114 voice 617-726-4447 fax 617-228-4609

Date: Tue, 24 Sep 2002 03:02:07 -0700 (PDT)

From: David Robertson <davidrobertson1@yahoo.com>

Subject: Cambodia Telemedicine, 24 Sept. 2002, Patient # 6, SOM YOEUN, female, 46

years old

To: JKVEDAR@PARTNERS.ORG, KKELLEHER@PARTNERS.ORG,

"Gere, Katherine F." < KGERE@PARTNERS.ORG>, ggumley@bigpond.com.kh,

gjacques@ucd.net, jacques@bigpond.com.kh

Cc: "Kedar, Iris,M.D." <IKEDAR@PARTNERS.ORG>,

Jennifer Hines <sihosp@bigpond.com.kh>, aafc@forum.org.kh, Bernie Krisher <bernie@media.mit.edu>, dmr@media.mit.edu,

telemedicine_cambodia@yahoo.com Please reply to dmr@media.mit.edu

Telemedicine Clinic in Robib, Cambodia 24 September 2002

Patient #6: SOM YOEUN, female, 46 years old, midwife at health clinic



Chief complaint: Upper abdominal pain on and off for three months.

History of present illness: Three months ago patient got upper abdominal pain on and off, pain like cramping, increased pain during early morning and gets better after taking medication like Cimetidine. On and off she gets these symptoms accompanied by nausea, excessive saliva, and headache.

Current medicine: Cimetidine on and off for one week.

Past medical history: Unremarkable

Social history: Unremarkable

Family history: Unremarkable

Allergies: Unremarkable

Review of system: Has abdominal pain, no chest pain, and no shortness of breath, has burping, no diarrhea, no fever, no cough, and has nausea.

Physical exam

General Appearance: Looks well.

BP: 100/60 **Pulse:** 80 **Resp.:** 20 **Temp.:** 36.5

Hair, eyes, ears, nose, and throat: Okay.

Skin: Warm to touch, no rash. **Lungs:** Clear both sides.

Heart: Regular rhythm, no murmur

Abdomen: Soft, flat, no mass, and positive bowel sound.

Limbs: Okay.

Assessment: Dyspepsia, gastritis.

Recommend: Can we cover her with medication like: - Famotidine, 40mg, twice daily, for thirty days.

Please give me any other ideas.

From: "Gary Jacques" <gjacques@ucd.net>

To: dmr@media.mit.edu Subject: patient #6

Date: Tue, 24 Sep 2002 20:00:46 -0700

I agree with your assessment. Give trial of cimetidine 400mg b.i.d for four weeks. If new symptoms such as fever develop she would need to see the nearset hospital for further evaluation. --Gary Jacques

From: "Kvedar, Joseph Charles, M.D." < JKVEDAR@PARTNERS.ORG>

To: 'David Robertson' <davidrobertson1@yahoo.com>

Cc: "Kelleher, Kathleen M. - Telemedicine" <KKELLEHER@PARTNERS.ORG> Subject: RE: Cambodia Telemedicine, 24 Sept. 2002, Patient # 6, SOM YOEUN,

female, 46 years old

Date: Tue, 24 Sep 2002 21:16:56 -0400

I agree with Montha that the best initial course would be Famotidine for 30 days.

Joseph C. Kvedar, MD Director, Partners Telemedicine Vice Chair, Department of Dermatology Harvard Medical School Two Longfellow Place, Suite 216 Boston, MA 02114 voice 617-726-4447 fax 617-228-4609

Date: Tue, 24 Sep 2002 03:09:26 -0700 (PDT)

From: David Robertson davidrobertson1@yahoo.com

Subject: Cambodia Telemedicine, 24 Sept. 2002, Patient #7, PEN SAMADY, male, 36 years

old

To: JKVEDAR@PARTNERS.ORG, KKELLEHER@PARTNERS.ORG,

"Gere, Katherine F." < KGERE@PARTNERS.ORG>, ggumley@bigpond.com.kh,

gjacques@ucd.net, jacques@bigpond.com.kh

Cc: "Kedar, Iris,M.D." < IKEDAR@PARTNERS.ORG >,

Jennifer Hines <sihosp@bigpond.com.kh>, aafc@forum.org.kh, Bernie Krisher <bernie@media.mit.edu>, dmr@media.mit.edu,

telemedicine_cambodia@yahoo.com

Please reply to dmr@media.mit.edu

Telemedicine Clinic in Robib, Cambodia

24 September 2002

Patient #7: PEN SAMADY, male, 36 years old, teacher



Chief complaint: Productive cough for one month and left chest tightness on and off for one year.

History of present illness: For one year he's had left chest tightness on and off, pain in localized area not radiating to anywhere, pain like dullness, sometimes like burning. It last about less than one hour. It happens every day, gets more pain when he walks or works and gets better when he relaxes. He gets these symptoms accompanied by cough with sputum, sweats at night, neck tenderness, and left side headache. He's had about five kg weight loss over the last year.

Current medicine: Unknown medication for one week.

Past medical history: In 1995 he got malaria until he became unconscious, then completed treatment with modern medicine.

Social history: Does not smoke but drinks alcohol.

Family history: His sister has DM Type II.

Allergies: Unremarkable

Review of system: Has chest tightness, has headache, has shortness of breath, has productive cough, but no fever, no diarrhea, and no abdominal pain.

Physical exam

General Appearance: Looks well.

BP: 120/60 **Pulse**: 88 **Resp.:** 24 **Temp.:** 37.3

Hair, eyes, ears, nose, and throat: Okay.

Neck: No JVD and no goiter.

Lungs: Crackle at 2/3 of left side, no chest deformity.

Heart: Regular rhythm, no murmur

Abdomen: Soft, flat, not tender, positive bowel sound, and no mass.

Limbs: Okay.

Assessment: Left lung pneumonia, muscle pain. Rule out PTB?

Recommend: Can we cover her with medication like:

- Amoxycillin, 500mg, three times daily, for ten days.
- Paracetemol, 500mg, four times daily, for ten days.

Or do we refer him to hospital for chest x-ray, sputum, gram stain, and AFB check?

From: "Gary Jacques" <gjacques@ucd.net>

To: dmr@media.mit.edu

Subject: Patient #7, Pen Samady

Date: Tue, 24 Sep 2002 20:09:22 -0700

I would not give ampicillin emperically, but would send to the apppropriate hospital to rule out Tb with a CXR, Sputum stains etc. --Gary

Jacques

From: "Kvedar, Joseph Charles, M.D." < JKVEDAR@PARTNERS.ORG>

To: 'David Robertson' <davidrobertson1@yahoo.com>

Cc: "Kelleher, Kathleen M. - Telemedicine" <KKELLEHER@PARTNERS.ORG> Subject: RE: Cambodia Telemedicine, 24 Sept. 2002, Patient # 7, PEN SAMADY

, male, 36 years old

Date: Tue, 24 Sep 2002 21:20:51 -0400

Because the symptoms are so long lasting, and have not had any apparent acute change, and because he is not febrile, I would not cover him with the antibiotics and pain reliever. I would favor sending him for a work up to hospital for chest x ray, sputum gram stain and afb testing

Joseph C. Kvedar, MD Director, Partners Telemedicine Vice Chair, Department of Dermatology Harvard Medical School Two Longfellow Place, Suite 216 Boston, MA 02114 voice 617-726-4447 fax 617-228-4609

Date: Tue, 24 Sep 2002 03:16:40 -0700 (PDT)

From: David Robertson <davidrobertson1@yahoo.com>

Subject: Cambodia Telemedicine, missed appointment, Patient PROM CHHIM To: ggumley@bigpond.com.kh, gjacques@ucd.net, jacques@bigpond.com.kh

Cc: Jennifer Hines <sihosp@bigpond.com.kh>, aafc@forum.org.kh, Bernie Krisher <bernie@media.mit.edu>, dmr@media.mit.edu, telemedicine_cambodia@yahoo.com
Please reply to dmr@media.mit.edu
24 September 2002

Dear Dr. Jacques,

Patient PROM CHHIM, male, 63 years old, missed his follow up appointment on August 5th. We have been following this patient for 18 months or so. His SHCH paperwork is attached. The patient is unemployed and his family is very poor; he did not have any money for travel in August and was afraid to ask for help.

Three other family members that we have been following in the Telemedicine program are also sick, and two of them are scheduled for follow up at SHCH on October 28. (His grandson visits Calmette Cardiology on October 29.) I try to coordinate patients to travel and share accommodations together whenever possible to save the Telemedicine program money.

May we send PROM CHHIM to SHCH on early morning of October 28 with his other family members?

Sincerely,

David

SHAMOUR HOSPIAL CENTR OF HOPE STRANOUR HOSPIAL CENTR OF HOPE STRANOUR HOSPIAL CENTR OF HOPE STRANOUR HOSPIAL CENTR OF HOPE Hosp. No.:
Center of HOPF
SIHANOUK HOSPITAL DATE: 31/5/02
Patient Name PRUM OHHHM Agg/Sex 63-H DV His
<u>a</u>
At: BP 100/ RR 24 P 80 T 369 02 Sat 36 Wt Kg
= 1 to pain (-) le sourcitation
5 (1) Eposyantuc pain (-) Respunsibilition
Vormitaling (d) attached (d) above 20
(-) Vormiting (+) diauhea (-) Vormiting (+) dia
- Lug = change Heart 2 Will 100
Other M. , I so I was
P-1- Stop motion !
I -1 - 200
CONTRACTOR OF THE PROPERTY OF
unitato (FIU) 05 / 08 / 012 manage 83 8 7
No. S. tinb 8730 look a mourissis of S. S. S. S.
IBINET: Buplupept: F Total AND 35 JUN
FAST TRACK CHART Date:
TO THE RESERVE TO THE
Patient Name, Age / Sex:
At:
VS: BP RR: P TO WE Kg
45

From: "Gary Jacques" <gjacques@ucd.net>
To: dmr@media.mit.edu
Subject: Prom Chhim
Date: Tue, 24 Sep 2002 20:52:13 -0700
Yes, send him to SCHC igaryn Oct with his paperwork and a note that fast track should facilitate his being seen. Thanks,